What is the best diagnosis?

- A. Myrmecia
- B. Keratoacanthoma
- C. Porokeratosis
- D. Verrucous carcinoma
- E. Chromomycosis

Verrucous Carcinoma

Pearls



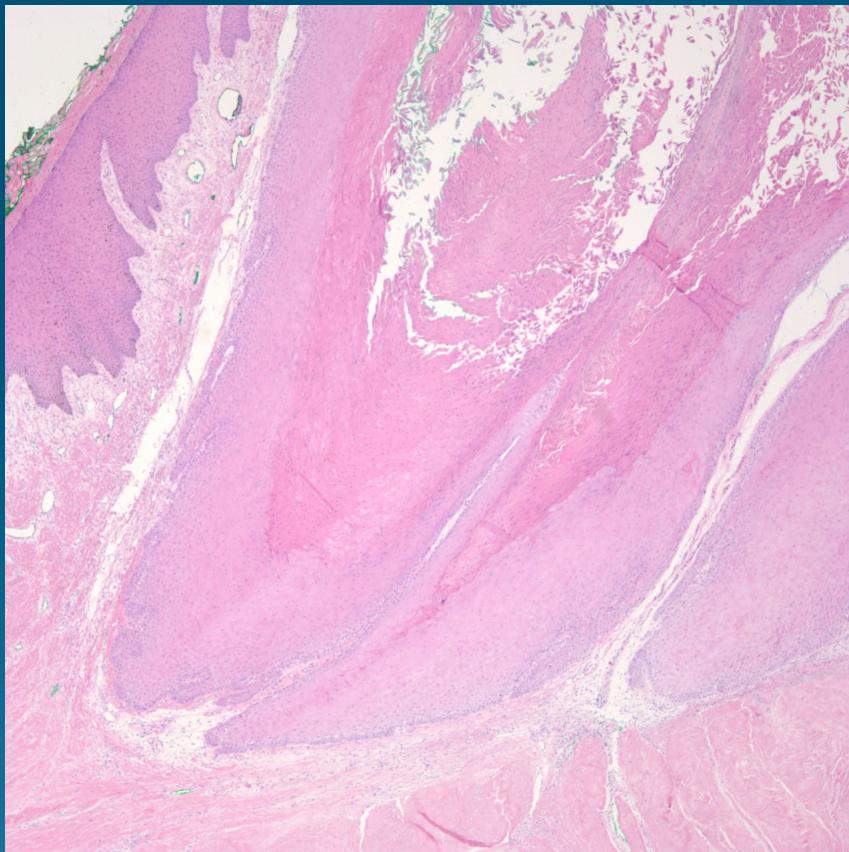

- Verruciform proliferation extending deeply into reticular dermis or submucosa
- Cytologically bland keratinocytes
- May have numerous dyskeratotic keratinocytes